

Ultralydsskanning Albue

Niels Honoré

Ultralydsskanning Albue

Anatomi

<https://www.youtube.com/watch?v=313-5Ij3JZ8>

Albue leddet

- ① Epicondyl lat
- ② Epicondyl med
- ③ Caput radii
- ④ Triceps longitudinelt
- ⑤ Triceps transverselt

Common extensor tendon insertion longitudinal



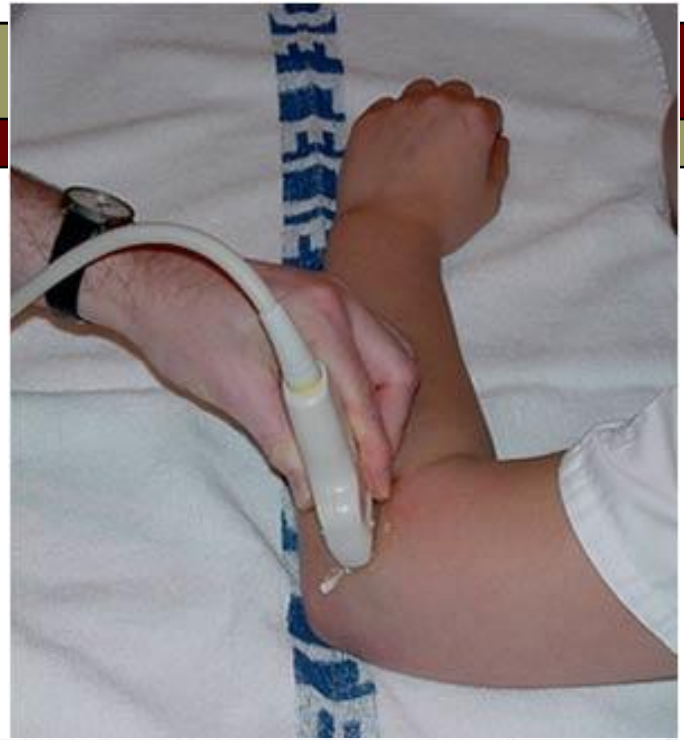

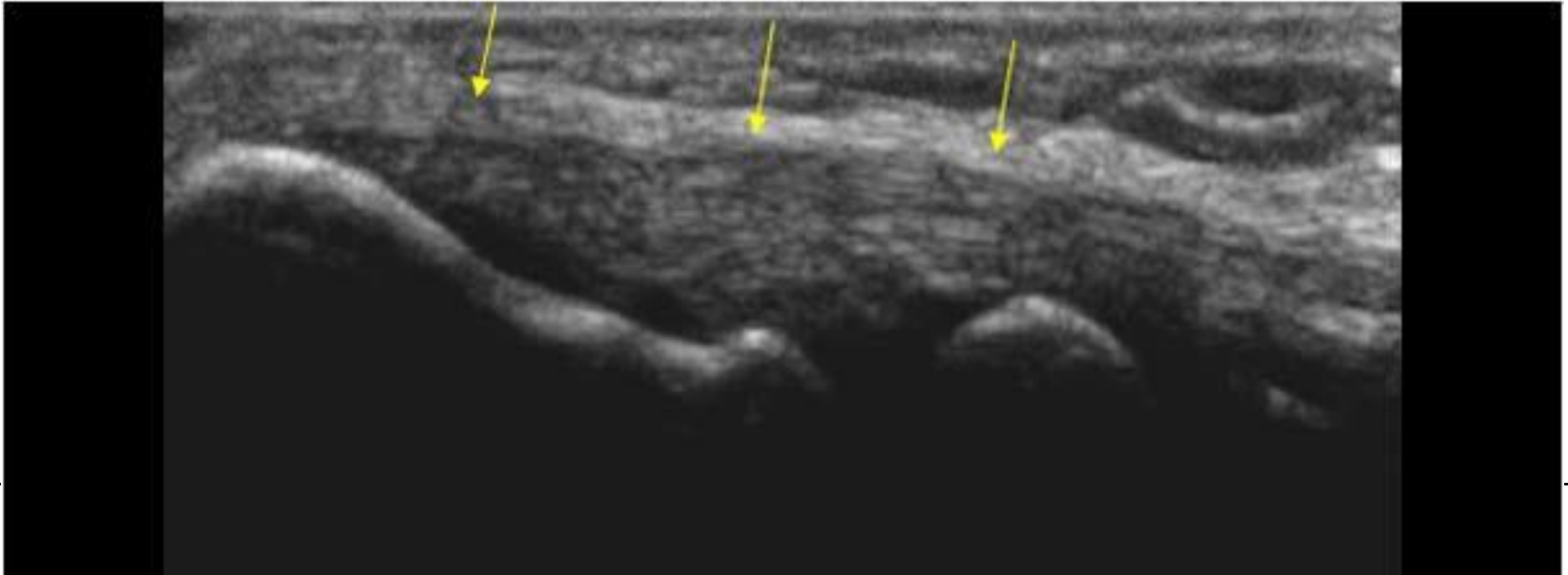

Common flexor tendon insertion longitudinal



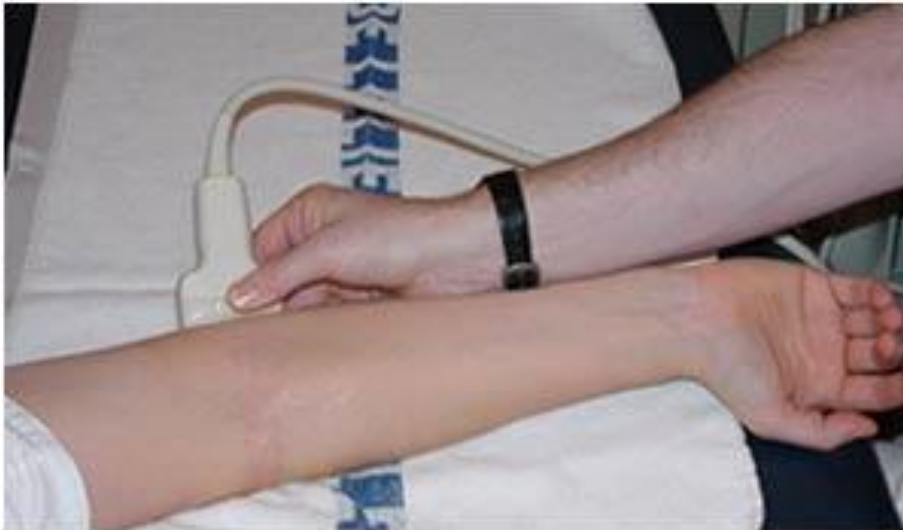

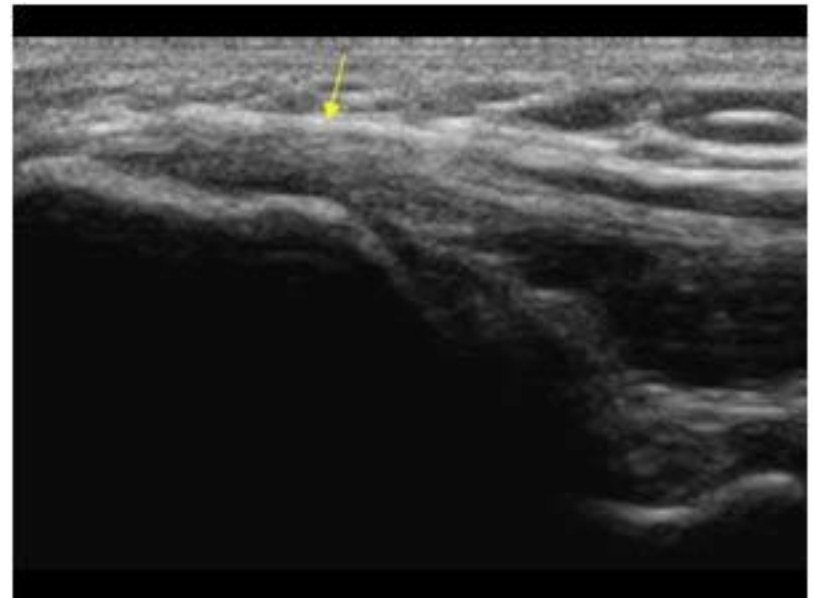

Radial head capsule longitudinal



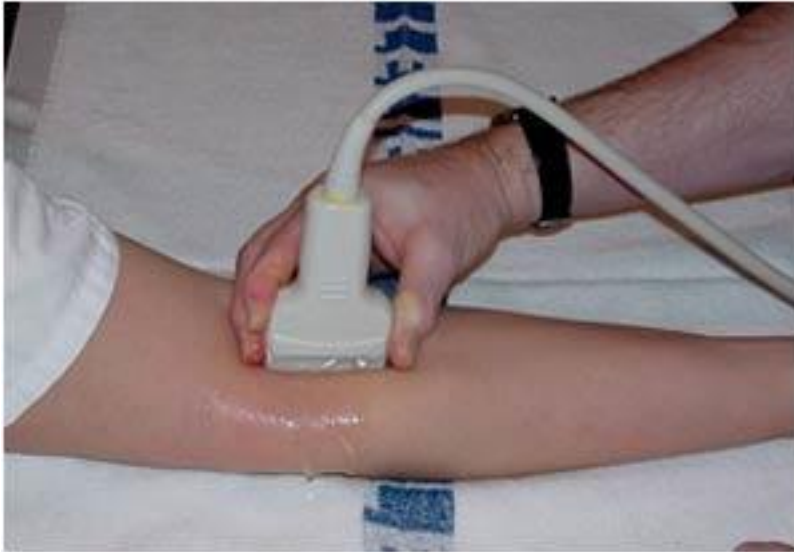

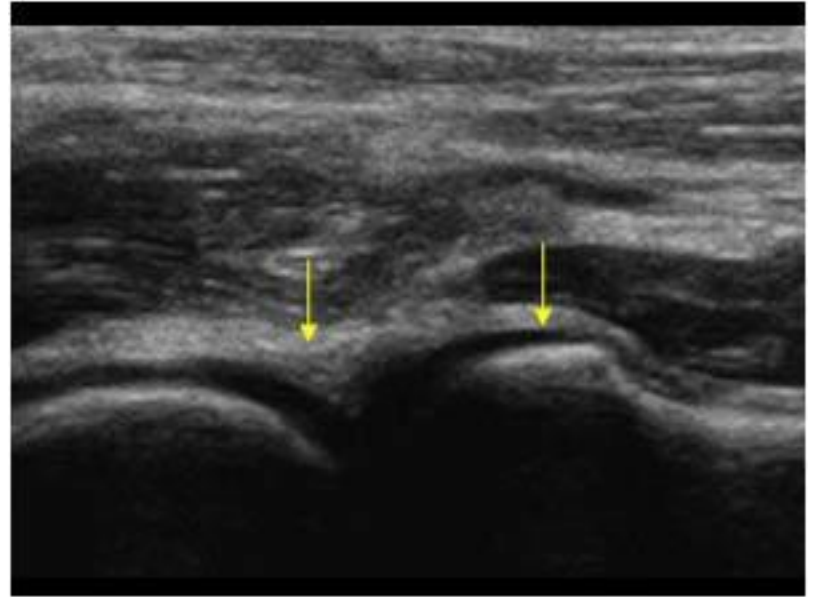

Triceps tendon insertion longitudinal



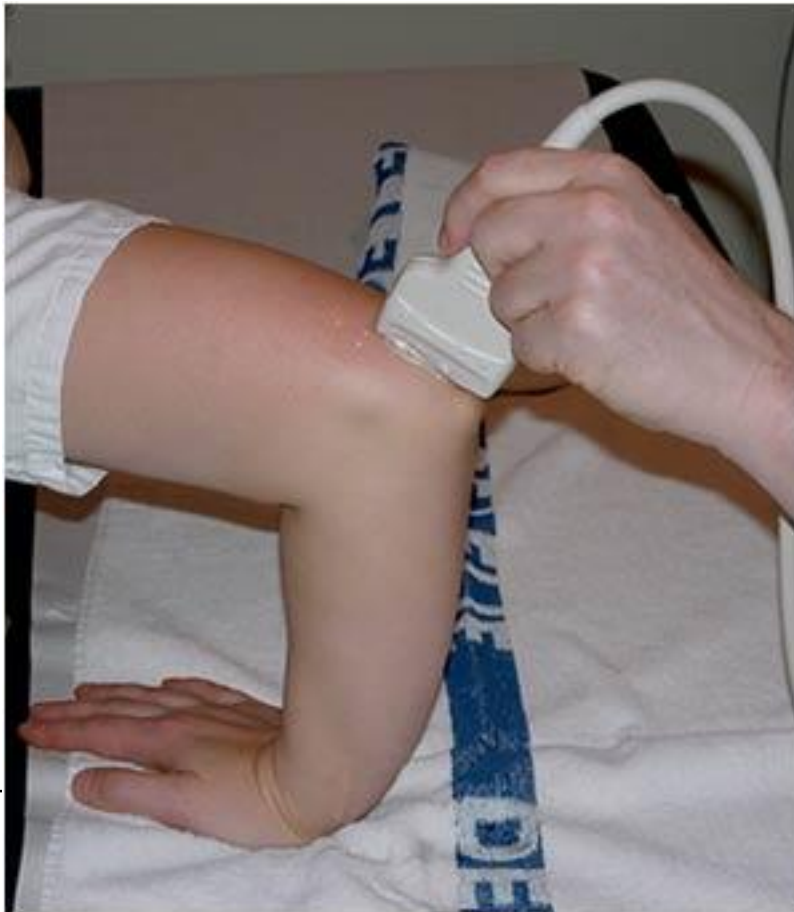

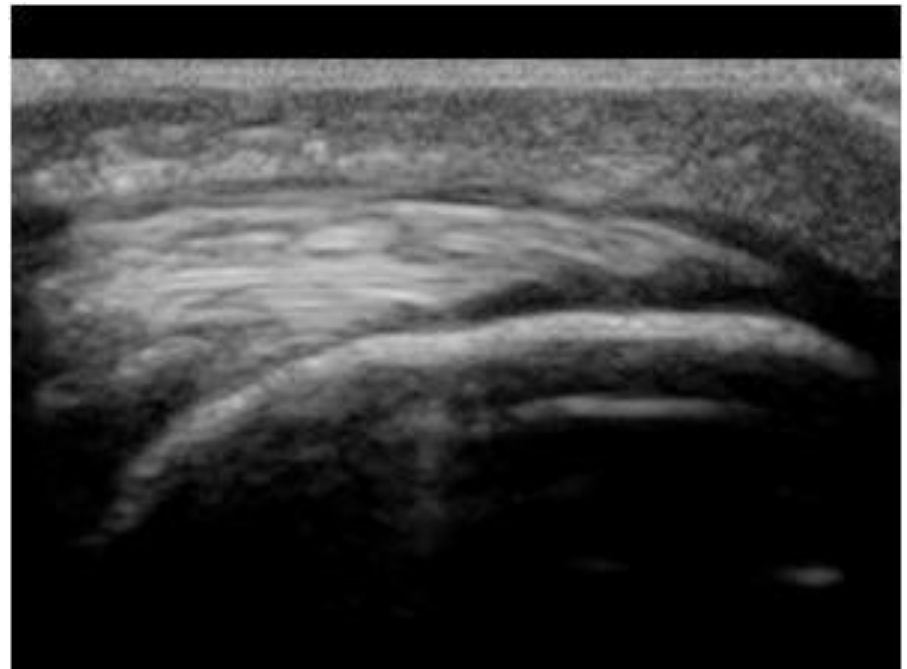

Olecranon fossa filled with fat transverse

